CT-guided damage control radiology





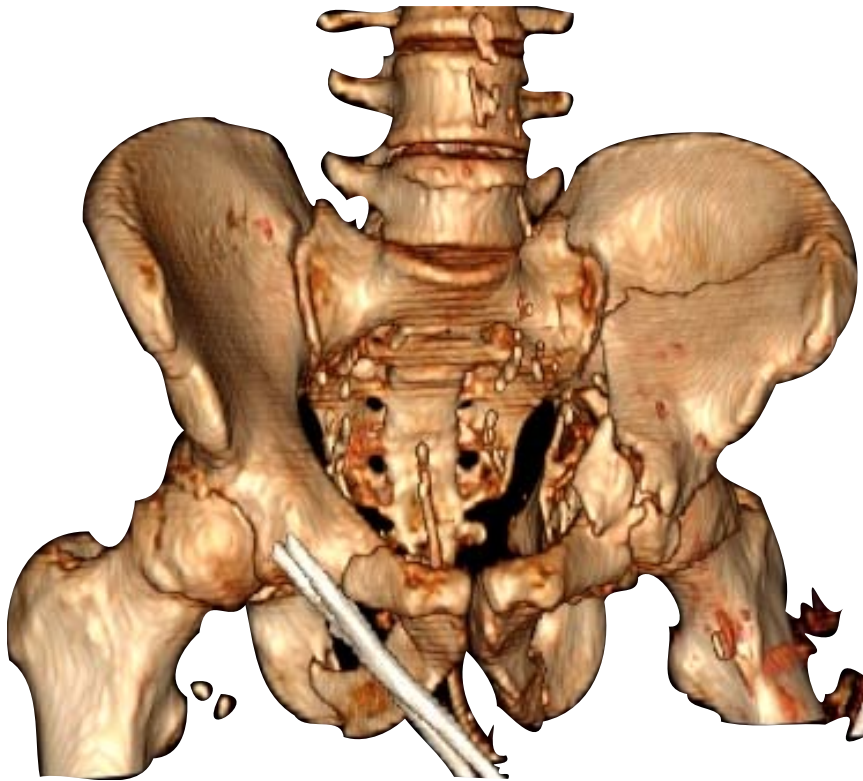

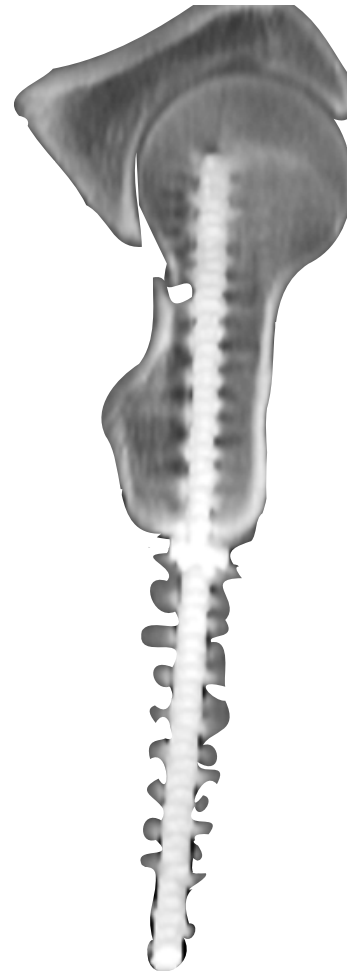

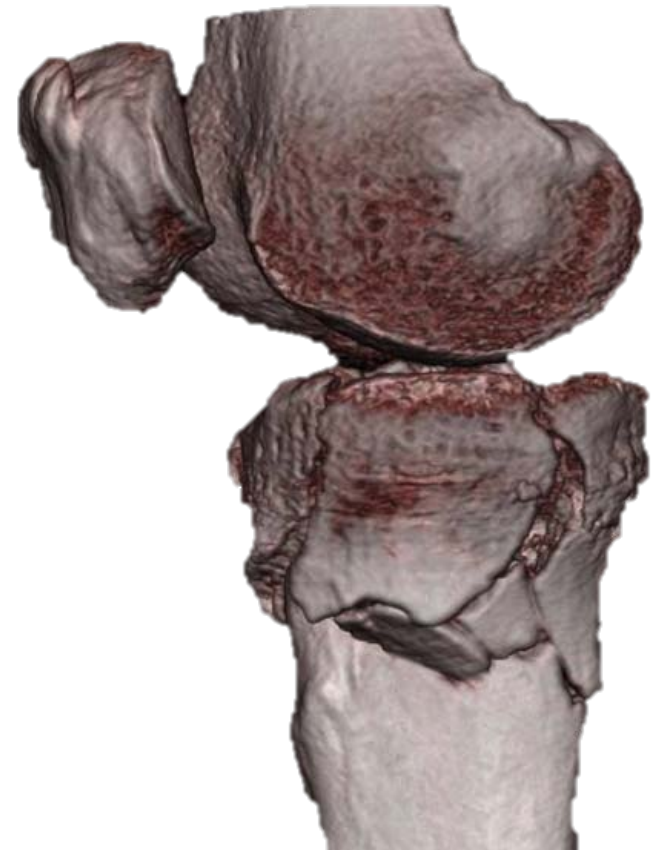

Case 5 - Complex pelvic fractures





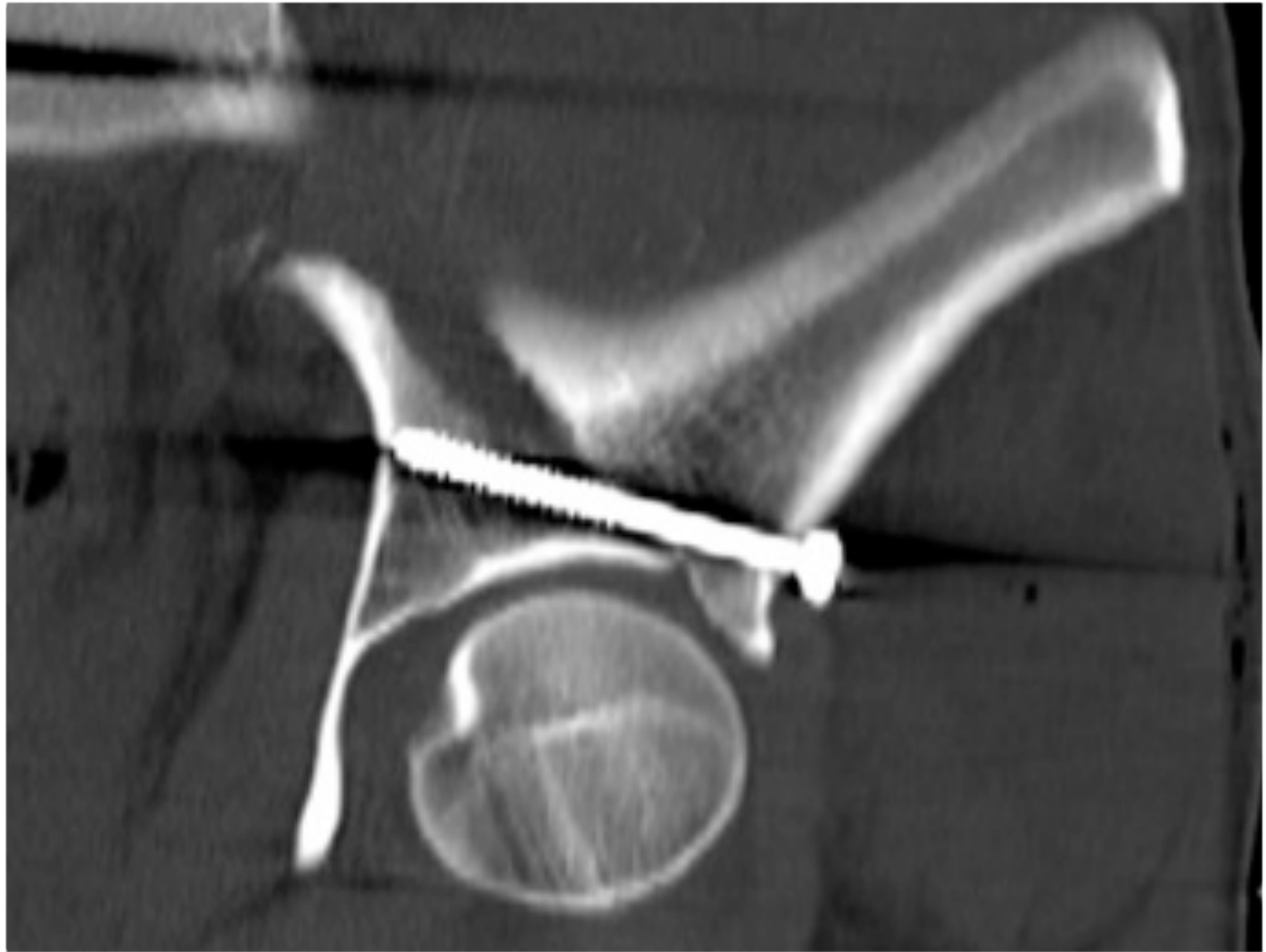

CT-guided damage control radiology

תודה
Dankie Gracias
Спасибо شكراً
Merci Takk
Köszönjük Terima kasih
Grazie Dziękujemy Děkojame
Ďakujeme Vielen Dank Paldies
Kiitos Täname teid 谢谢
Thank You Tak
感謝您 Obrigado Teşekkür Ederiz
Σας ευχαριστούμε 감사합니다
Благодарю
Bedankt Děkujeme vám
ありがとうございます
Tack