Radiologische Zeichen - tarsalen Koalitionen

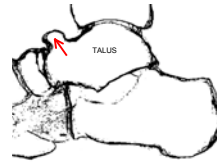

Talusnase -
talar beak



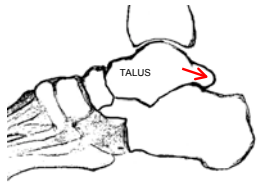

Reverse talar
beak

anteater -
Zeichen



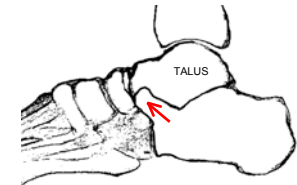

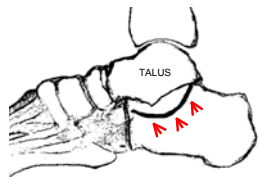

C -
Zeichen

Reverse
anteater -



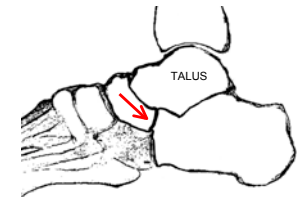

Drunken
waiter

